

## Pictorial CME

---

### Clinico-sonographic quiz

Aruna Nigam, Pikee Saxena, Sarita Chaudhary

A primigravida with 24 weeks period of gestation presented with polyhydramnios in antenatal clinic. Her obstetric ultrasound is shown in figure A. What is the most probable diagnosis?



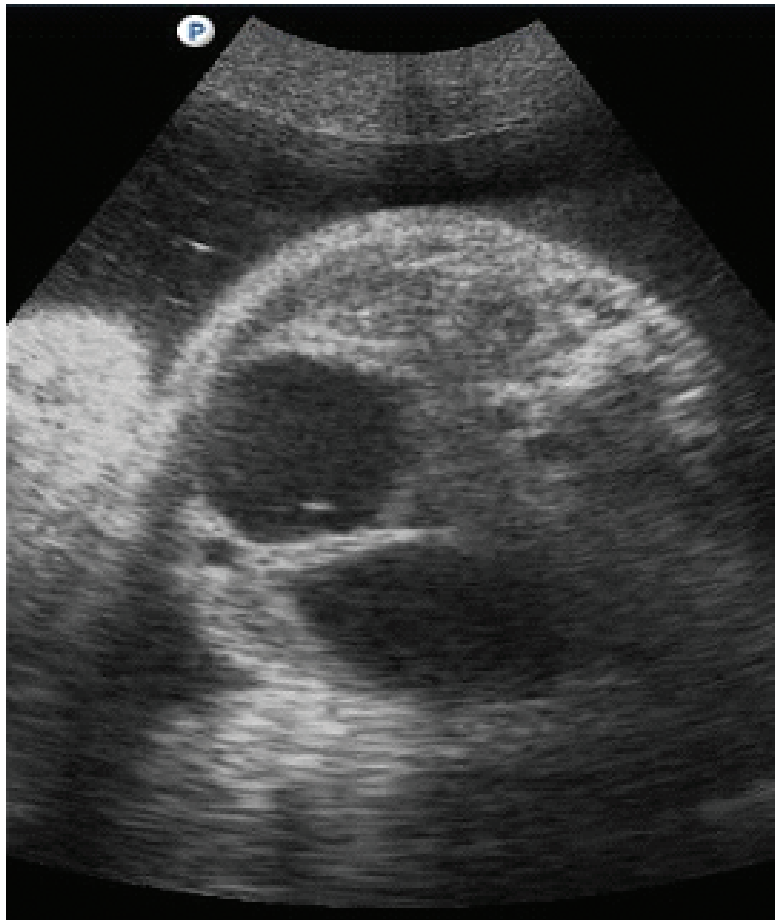

Figure A

*Answer on page 82*

---

Department of Obstetrics and Gynaecology, Lady Hardinge Medical College & associated hospitals, New Delhi-110001. India.

**Corresponding Author:** Dr. Aruna Nigam, Small Registrar Flat No. 2, LHMC Campus, New Delhi 110001, India

Email : prakasharuna@hotmail.com

**Received :** 01-05-2011 | **Accepted :** 13-05-2011 | **Published Online :** 17-05-2011

This is an Open Access article distributed under the terms of the Creative Commons Attribution License ([creativecommons.org/licenses/by/3.0](http://creativecommons.org/licenses/by/3.0))

**Conflict of interest:** None declared      **Source of funding:** Nil