

## Pictorial CME

### Clinico-Sonographic Quiz

Aruna Nigam, Sarita Chaudhary, Chitra Raghunandan

A 24 year old primipara patient presented in the casualty with the complaint of retention of urine and heaviness in lower abdomen following delivery of male baby 6 days back at home. Per speculum examination shows rounded, oedematous mass in the vagina. Which of the following transabdominal ultrasonographic picture corroborates with her clinical findings?



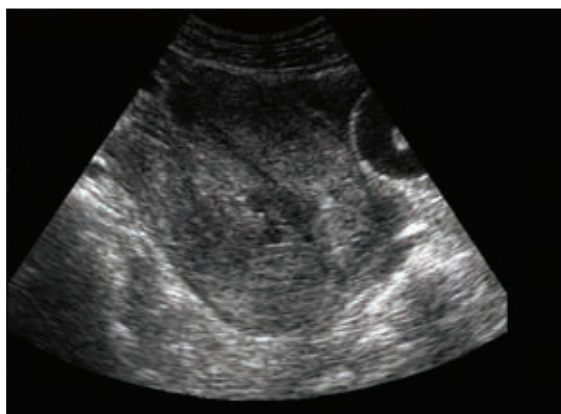

Figure A



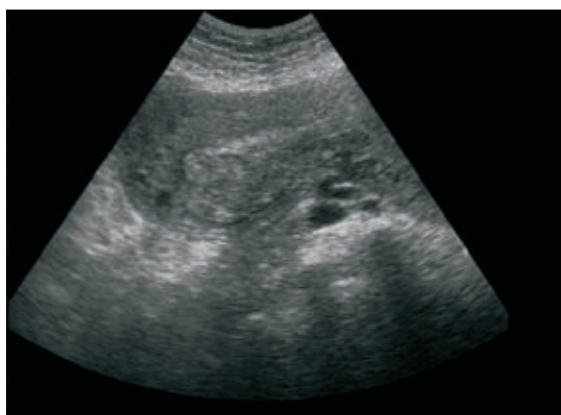

Figure B

*Answer on page 149*

---

Department of Obstetrics and Gynaecology, Lady Hardinge Medical College & associated hospitals, New Delhi-110001. India.

**Corresponding Author:** Dr. Aruna Nigam, Small Registrar Flat No. 2, LHMC Campus, New Delhi 110001, India

Email : prakasharuna@hotmail.com

Received : 02-05-2010 | Accepted : 30-06-2010 | Published Online : 12-07-2010